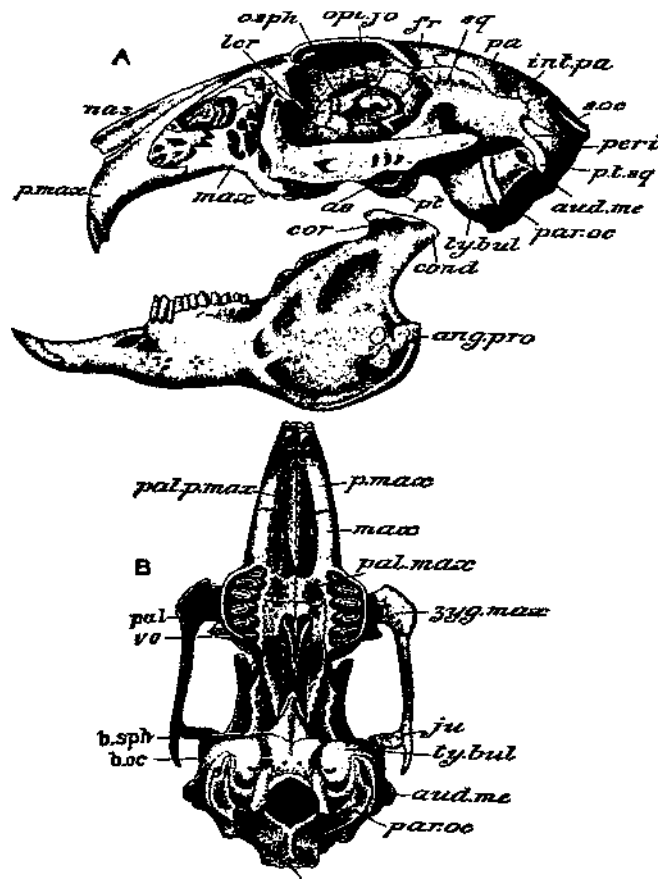




FIGL. 246.—*Lepus cuniculus*. Skull. A, Lateral view ; B, ventral view.
 Angular process of mandible ; *as*, alisphenoid (external pterygoid process)
 external auditory meatus ; *b.oc*, basioccipital ; *b.sph*, basisphenoid
 ; *cor*, coronoid process ; *fr*, frontal ; *int.pa*, inter-parietal ; *jug*, jugal ;
lor, lacrimal ; *max*, maxilla ; *mts*, nasal ; *opt.fo*, optic foramen ; *osph*, orbitosphenoid
pal, palatine ; *pal.vn*, palatine plate of maxilla ; *pal.p.max*, palatine process of
 premaxilla ; *par.oc*, paroccipital process ; *peri*, petrotic ; *p.max*, premaxilla ;
 pterygoid ; *p.t.sq*, post-tympanic process of squamosal ; *pt*, supraoccipital ;
 squamosal ; *ty.bul*, tympanic bulla ; *vo*, vomer ; *zyg.nc*, zygomatic process of
 maxilla. (From Parker and Hissvrell's